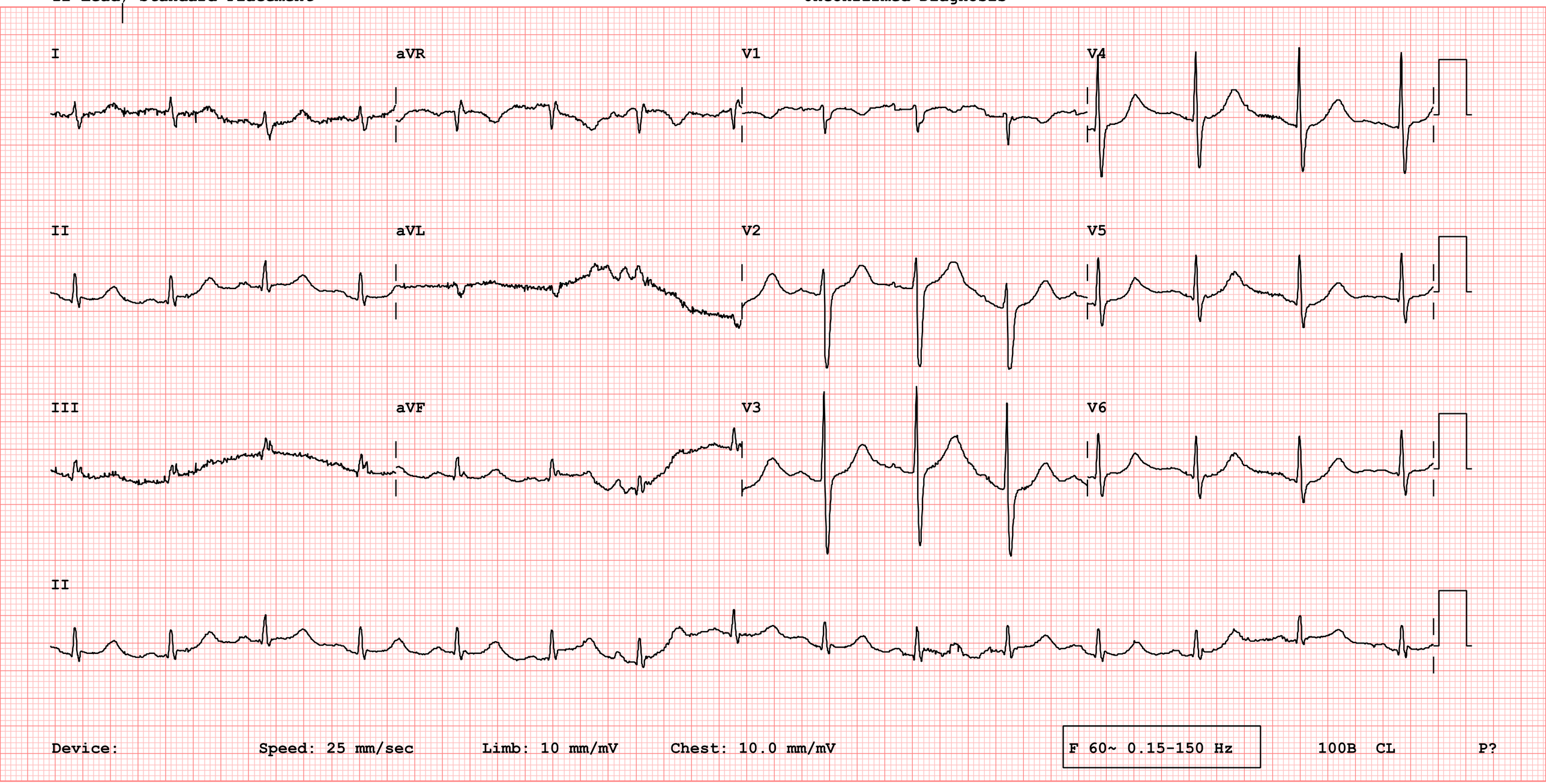
MARUPAKA VEERAMMA 17/11/2020 10:34:31

65 Years Female SRINIVASA HEART CENTRE,HNK,WGL.

Rate	88	. SINUS RHYTHM	normal P axis, V-rate 50- 99
RR	682	. BORDERLINE RIGHT AXIS DEVIATION	QRS axis (81, 90)
PR	170	. BORDERLINE LOW VOLTAGE, EXTREMITY LEADS	all extremity leads <0.6mV
QRSD	102	. PROLONGED QT INTERVAL	QTc >500mS
QT	426		
QTcB	516		
QTcF	484		
--AXIS--			
P	41		
QRS	86		
T	44		

- ABNORMAL ECG -

12 Lead; Standard Placement Unconfirmed Diagnosis



Device: Speed: 25 mm/sec Limb: 10 mm/mV Chest: 10.0 mm/mV F 60~ 0.15-150 Hz 100B CL P?